





ESTIMATE CERTIFICATE TO WHOM IT MAY CONCERN

This is to certify that Shri/Ms. Satyam Verma Age 14 months Gender M
S/o Mr. Vishnu Verma is getting treatment under Ophthalmology Dept
vide registration no. _____ UHID No. 107475311
is suffering from Retinoblastoma

He/she has been advised for surgical items for IAC procedure of 1 cycles for _____ regimen and the
approximate cost of the total treatment is Rs. one lakh one thousand four hundred
(in words) rupees thirty eight rupees

Item-wise break-up of expenditure of the estimate (if applicable) is as below.

1. INJECTION OMNIPAC/LOMERON 300mg/50ml	1000RS
2. THREE WAY CONNECTOR(BD)-1	268Rs
3. SHORT CONNECTING TUBES WITH 3 WAY-2	120Rs
4. LONG CONNECTING TUBES WITH 3 WAY-2	308Rs
5. LUER LOCK SYRINGES 10ml/0.1ml-1	43Rs
6. MEDICUT 18G/PUNCTURE NEEDLE 18G/21G-1	315Rs
7. EXCHANGE GUIDEWIRE(TERMO) 150cm, 32 ANGLED-1	2226Rs
8. DOUBLE LARGE BORE Y-CONNECTOR(MERIT)-1	1250Rs
9. FEMORAL SHEATH(ARROW) 5F X 7.5cm-1	1224Rs
10. ENVOY SF-1	12584Rs
11. MARATHON-1/HEADWAY 21	52700RS
12. HYBRID/MIRAGE-1	26900Rs
13. INJECTION MELPHALON 50mg/10ml	2,500Rs
14. INJECTION TOPOTECAN 2.5mg/2.5ml	4,000Rs
15. INJECTION CARBOPLATIN 150mg/15ml	1,000Rs

This estimate certificate is being issued to avail financial assistance for treatment only.

The said estimate certificate is valid and applicable to avail financial assistance from Rashtriya Arogya Nidhi (RAN), Delhi Arogya Nidhi (DAN), State Illness assistance fund, Prime Minister's Relief Fund, Health Minister's Discretionary Fund (HMDF), Central area development fund, CM relief fund, and fund from other sources.

This estimate Certificate is also applicable for Govt./PSU's employees and beneficiaries of ESI.

This cheque is to be issued in favor of "Director AllMS, New Delhi".

Name & Signature of Consultant with Stamp)

Dr. Ashish / Dr. NINETEEN
15/11/2025



अ० भा० आ० सं० अस्पताल/A.I.I.M.S. HOSPITAL
बाहिरंग रोगी विभाग /Out Patient Department

— शिगरे धुगरेन नरु ३१/SMOKING IS PROHIBITED IN HOSPITAL PREMISES



Unit
Dept.

बाहिरंग रोगी विभाग
A.I.I.M.S. HOSPITAL
Unit: 107/73211
AMHA
Tel: 011-26583600
Fax: 011-26583601
Dept No: 20260030012735
BATHAM

OPR-6

कतरे / Room
C-210
Queue /
F65
Unit: Paediatric

Unit No./O.P.D. Regn. No.

Unit/Address

S/O VISHU
F65/210 / 107/73211
S/O POOJA COLONY, LONI GHAZIABAD
UTTAR PRADESH, INDIA
Ph: _____
Follow Up Patient General Rx. C



Dr. P. V. S. Verma
Reporting: 08-51-10
18/04/2023

न/Diagnosis

दिनांक/Date

उपचार/Treatment

5/1
8:30

N/V → POC @ 2pm

21/04/25

Dr. Poojana Schoups PR
DM Resident
Pediatric Oncology
AIIMS, New Delhi

CLEAN AND GREEN AIIMS / एक का बरु सकेन, सयकल से बाय कल
अंगदान-जीवन का बहुमूल्य उपहार/ORGAN DONATION - A GIFT OF LIFE
O.R.B.O., AIIMS, 26583600, 26583444, www.orbo.org Helpline - 1060 (24 hrs service)



उपचार Treatment

$$14 \mid 12 \mid 24$$

WBC - 10,800

$$Z \rightarrow 34.87$$
$$L \rightarrow 54.7\%$$

LE Chemoreduced EORB

Cancelled three

Current Reports

Date of Admission :- 1/1/2024

7:30 am

Ward 1A

Navyo

कृपया इस कार्ड को सुरक्षित रखें तथा अस्पताल में दिखाने के समय हर वक्त साथ लायें।
Kindly keep this Card safely and take it with you every time you visit the hospital.

Kindly keep this Card safely and bring it on your follow-up visits.

1. धूम्रपान निषेध 2. कूड़ा कर्कट केवल कूड़ेदान में ही डालें 3. धुकिये नहीं

1. No Smoking

2. Use Dustbin

3. No Spitting

विज्ञान केंद्र
Ophthalmic Sciences
नई दिल्ली-1100
nces, New Delhi-1100
ATION RECORD

वैद्यकीय शिक्षा
Marital Status
संस्थान
Occupation

उपनाम
Name
पिता
Father's Name
वर्ग
Ward

AGE
Sex
Village
Religion
Status

Referred by Dr.
S. P. Sharma

Requesting Doctor
P. R. G. T.

Date: 11-3-25

Findings:
Exophthalmos
Exophthalmos

Referring doctor my patient
RHO. (RE) Required GRSRB

Diagnosis or Impression :
(LE) Chemo-induced GRSRB

W/O VEC . Chemotherapy.
Plan : (LE) Emulsion
PAC has asked. ECHO JHA
for? VI

Recommendations:
Kindly refer ECHO & give Chem
Therapy

Dr. Khosla (9311772020)

R. B. Centre (Eye Centre)		Patient No.		अनुनाम व दिन	
UHID: 107475311		Date: 09-04-2025		Section and Day VI	
Dept. No.: 20240059054131		Retinoblastoma-Dr. SR/JR		धरार व शनिवार	
Clnic. No.: 2024/RB/137		RB-VI-R142B(A.N)		Wednesday & Saturday	
SAYAM		Unit-VI		कमरा नंबर	
A/O: VISHNU		Room No.: 142		Cabin No.	
Address: MLPODHA COLONY LONG (BAGH) RAJ. UTTAR PRADESH.					
Mobile: 9811278311					
Prof. Radhika Tandon's Unit					
रोगी का नाम Name of the Patient		पुत्र/पुत्री/पत्नी S/D/W		लिंग Sex	आयु Age
					पता Address
दिनांक DATE	विभाग DIAGNOSIS				
	उपचार Treatment				
	Ⓡ Grp. B Leachuction Best Evr done on 18/3/2025 was planned for plaque Primary tumor for surgical active lesion. Advice for ly. Evr & decide for further course Delayed in of treatment possibly due to				
Kindly keep this Card safely and bring it on your follow-up visits 1. No Smoking 2. Use Dustbin 3. No Spitting					

4/25

do (A) up multifocal B LB

(C) up E LB

received 6# HDCEV, last received in Nov'24

instrument evaluation on 10/3/2025 (C) eye

HRT → no HRF
3/0 poorly differentiated RB c calcification
silene, iris, vitreous body choroid, on
including its vit and free of tumor

EUR (C) eye → active mass → Plaque biopsy
almost fully regressed
mass c calcific sub → done on
partially active mass → the 2 lines

child is planned for plaque surgery
has been told to meet on same on
monday.
2# in optal → on week.

10/w Prof. R. Setu wati

↓
H/O B/L and
multifocal disease,
possibility of RB1
gene mutation. To
do RB1 gene mutation
In such a case may be
best to avoid RT and
consider for IAC

Adv Adv
(H/O) in OPD on 12/4/2025.

Plan → RB1 gene mutation
optical review

Sumit
SA



Anaesthesia Record

Dr. Rajendra Prasad Centre for Ophthalmic Sciences
All India Institute of Medical Sciences, New Delhi-110029

Name: Catpau Age/Sex: 1 year / male UHID: 10742531 Ht/Wt: 9 kg CL No.:
ASA Grade: 1 2 3 4 5 E Diagnosis: Procedure: OPD Mobile:

Significant history/ medication:

FTND / CIAB / No h/o NICO delay
No asthma / RTI / fever

Prematurity: Yes/No No

Post gestational age:

Cyanosis / apnoea: -

Previous Anaesthesia Exposure & its complications:

Congenital Anomalies/Syndrome: -

Airway examination: Mouth opening: (N) pediatric airway Mallampati Class: Teeth: Tongue:

Neck movements: Retrognathia: High arched/cleft palate: Tonsils:

Intubation: simple / difficult

Respiratory System: Resp. Rate:

Auscultation: B/L NVBQ

Cardiovascular System: Pulse rate/ Heart rate:

Heart Sounds: S, S, S Murmur:

Any Significant finding:

Preop. SpO₂:

IV access: easy / Difficult

Nervous System: MR / Delayed mile stones / CP / Seizures (-)

Musculoskeletal system examination: head holding / difficulty in walking/ climbing stair doing every day tasks

Investigations: HB:

RFT

LFT

TFT

X-Ray Chest

ECG

ECHO

CT Brain

MRI

Not adequate

29/1/25

Amie for review

- No fever spikes.
- No lymphomas.

Concerns - Cough ↓ but persisting.

- Nasal congestion +
- No fever.

- Multiple wheals over the skin x 2 days with itching.
? (Insect bite allergy)

- No maculopapular lesions.

Advice:

1. Nasodent drops 2' B/N TDS.

2. Syp. Ascoril 2ml BD.

3. Syp. Ataxax 2ml BD. X 3d

4. Syp. Cetirizine 2ml BD

5. R/W 1/2/25 for clinical assessment.

W/ 29/01/25
NAME: _____
DATE: _____
SIGN: _____

Sd/ Pn

Dr. Sarita S.
DM, Pediatric Oncology
AIIMS, New Delhi
DMC-109688

last EVA (Jan 24) $\leftarrow$ Rt. regressed
Lt. chemoregressed Gp E $\rightarrow$ no 202

Plan ~~Enucleation~~ Enucleation as planned coming Wednesday.

F/U 8/3/25 if Enucleation not performed

[Signature]

5/03/25

Bilateral retinoblastoma

(Rt) Group B multifocal

(Lt) Group E

Post 6 cycles G₀ HDCEV.

o (Rt) eye - TTT during

o (Lt) eye enucleation primary implant under GIA.

Plaque therapy planned.

iv $\rightarrow$ Followup @ RPC for HPE report

$\rightarrow$ N $\rightarrow$ 31/03/25 POC @ 2pm

Dr. Rakana Schaefer PR
DM Resident
Pediatric Oncology

[Signature]

24.12.18 B/LC RB < Multiple Group B

(L) Group E

(R) G#HDCUV

Wcs planned for Emulation
Discharged on view of ORL & viral Exantem.

Seth Ma'am

- Guga & told printing.

movement

chest: B/L H/C equal
No added sounds.

Cvs: (N) S1, S2 heard
No murmur

P/A: Sg1. NT
NO OM

Cns: WNL

Adv: - EDA date from
KPC.

- Syp. cetirizine (5/5)
2.5 ml to OD HS →
x 5d.

- Syp. PCM (200/5)
2.5 ml SOS.

- Nasodex drop
1 drop in both
nostril qsh.

- N/V in OPD on.
29/01/2018
CBLM/LF

Shirish
SR/PO.

RECEIVED
23/01/25
(10K)

DR. SHIRISH CHANDRA
General Physician
Fazlur Rahman
Chief of Pediatrics
All India Institute of Medical Sciences
New Delhi - 110029

19/04/25

No fresh complaints.

Planned for single drug IAC (Melfalan) & HT

ARV

____ RPC followup

____ $\frac{N}{V}$ $\rightarrow$ 2/04/25 POC @ 2pm



   Dr. Rishana Schique PP
DM Resident
Pediatric Oncology
AIIMS, New Delhi

1/02/2025

#10 Retinoblastoma

Group B

Received ② cycles of #10.0.0.0
(12/11/24)

↓

Planned for Enucleation (on 18/12/24) → can
27/1
28

②

C/o cough improved significant

No fever

No cytopenias

(ANC = 3160)

27/1/25

C/o macular lesions on skin, think 2 last days

o/w itching

improved =

URI - settled.

O/E well child

Chest :- clear
B/L NVBS
No crackles

Plan:- ① To do Enucleation
(+ RPE)
(Monday 27/1)

CNS
P/A
CVS } normal

② R/w on Monday
(even)

1/3/25

Rt. Gyr Multifocal RB
Lt. Gyr E

Last chemo in Nov'24

Enucleation of Lt eye deferred 24/2/25 due to UR TI

① 2 ciprox 2° 700 24h 201
 (in 21
 ext auditory
 middle dis)

③ Dis @ next OPD visit on
 6/1/25
 Monday
 POC clinic 2PM



6/1/25

Missed OPD appointment
 on 6/1/25

DAYCARE:

do ② ear pain x 1 day
 ② ear discharge +rd → decrease since
 before → currently
 no discharge

No fever

ation
 ted
 6/1/25

Adv

- ssp. pen (250mg/sml) 3.5ml sos

ENT opinion

6/1/25

- old ciprox 2° tds x 5 days

~~(N/V) in PSC clinic on Thurs~~

ATLAS PHARMACY
 8/1/25
 (12)

~~(N/V) in OPD~~

(N/V) in Thursday PSC clinic at
 2pm

June 28

portions of my body for medical, scientific or educational purpose provided my identity is not revealed by the pictures or by descriptive text accompanying them.

11. For the purpose of advancing medical education, I hereby give consent to the admittance of observers to the operating room.
12. I also give consent to the disposal by hospital authorities of any tissues of parts which may be removed during the course of operative procedure / treatment.
13. **SPECIAL CONSENT FOR REMOVAL OF AN EYE (ENUCLEATION / EVISCERATION / EXENTERATION)**
hereby consent to removal of my right / left eye. I have been explained the consequences and fully understand that I will be losing the eye with no possibility of vision in the future.

I CERTIFY THAT THE STATEMENTS MADE IN THE ABOVE CONSENT LETTER HAVE BEEN READ OVER AND FULLY EXPLAINED TO ME IN MY MOTHER TONGUE AND I HAVE FULLY UNDERSTOOD THE IMPLICATIONS OF THE ABOVE CONSENT AND FURTHER SUBMIT THAT STATEMENTS THEREIN REFERRED TO WERE FILLED IN AND ARE NOT INAPPLICABLE / PARAGRAPHS STRICKEN OFF BEFORE I SIGNED / PUT MY THUMB IMPRESSION.

DATE: 15/04/15 Signature of Patient / Thumb Impression: _____ Name & Address of the nearest relative: _____

Name: _____
Signature, Name and Address of the Witness: _____
1. _____ 2. _____ Tel. (O) 9990289086
Fax: _____

WHEN PATIENT IS A MINOR OR UNABLE TO AFFIX SIGNATURE DUE TO MENTAL OR PHYSICAL DISABILITY

1. Name _____ Signature _____ Address _____	Signature / Thumb Impression: <u>[Signature]</u> of Natural Guardian / Guardian <u>[Signature]</u> Name (in Block Letters) _____ Address <u>M 540 Bojaca cat</u> (gnd) Relationship with Patient _____ Tel. (O) _____ (R) _____
2. Name _____ Signature _____ Address _____	

I CONFIRM THAT I HAVE EXPLAINED THE NATURE AND EFFECTS OF THE OPERATION / TREATMENT TO THE PERSON WHO HAS SIGNED THE ABOVE CONSENT FORM.

SIGNATURE OF DOCTOR-IN-CHARGE

NAME _____

DESIGNATION _____

DATE: _____



Histopathology Report

Ocular Pathology

Dr. Rajendra Prasad Centre for Ophthalmic Sciences

All India Institute of Medical Sciences

Ansari Nagar, New Delhi - 110029, India

2025

Name of the Patient: Satyam

Lab Reference No. : 25-517

Age : 1.5 Years Sex : Male

Received on : 18/3/2025

UHID No. : 107475311

Date of Report : 23/3/2025

Ward : 1A Bed No. : 124

Unit Incharge : Prof. Tandon.

Nature of the Material Submitted : Enucleation.

Report :

- Left eye enucleation specimen (chemoreduced).
- Sections reveal microscopic foci of poorly differentiated retinoblastoma cells with calcification.
 - Sclera, iris, ciliary body, choroid and optic nerve including its cut end are free of tumour.
- AJCC - TNM-ypT1 NoMo.

Reported By

Consultant : Dr. Seema Kashyap



Histopathology Report

Ocular Pathology

Dr. Rajendra Prasad Centre for Ophthalmic Sciences

All India Institute of Medical Sciences

Ansari Nagar, New Delhi - 110029, India

Name of the Patient: Satyam

Lab Reference No. : 25-5

Age : 1.5 Years Sex : Male

Received on : 18/3

UHID No. : 107475311

Date of Report : 23/3

Ward : 1A

Bed No. : 124

Unit Incharge : Prof.

Nature of the Material Submitted : Enucleation.

Report :

Left eye enucleation specimen (chemoreduced).
- Sections reveal microscopic foci of poorly differentiated retinoblastoma cells with calcification.
- Sclera, iris, ciliary body, choroid and optic nerve including its cut end are free of tumour.
AJCC - TNM ypT1 NoMo.

Reported By

Consultant : Dr. Suman

15/4/22

ECR 1 unit 6

~~Dr. N. Jayaram~~
Dr. N. Jayaram



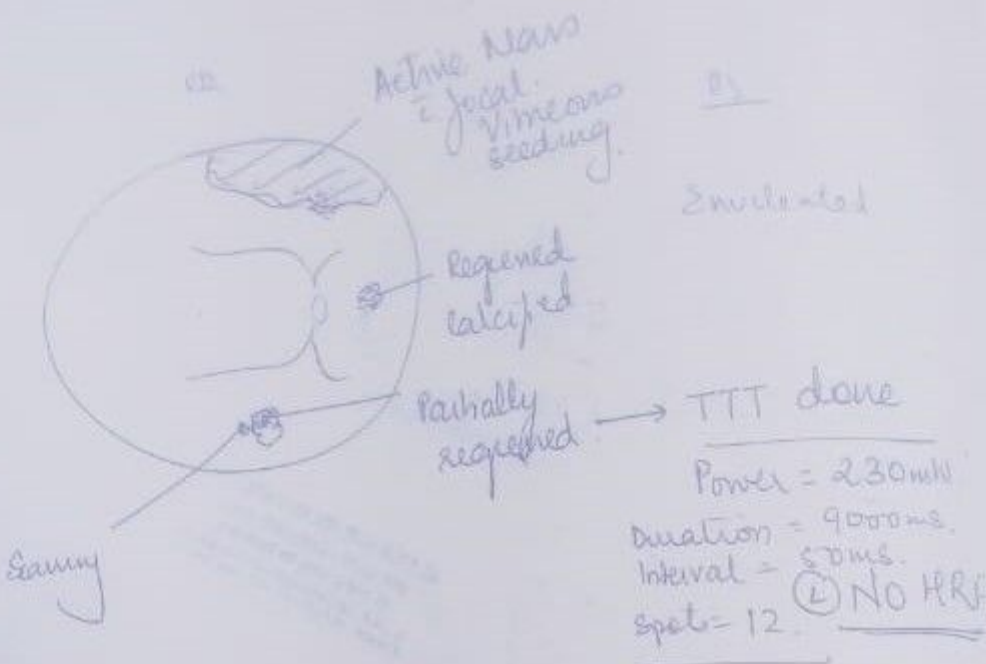

Power = 230mW
Duration = 9000ms.
Interval = 50ms.
Spot = 12. NO HRF

① 2nd myelin BT 10x 5 days.

② Patient will sent for histology,
but has not brought cards today.

③ Dr. R. Seth

Refused to consider ④ IAC



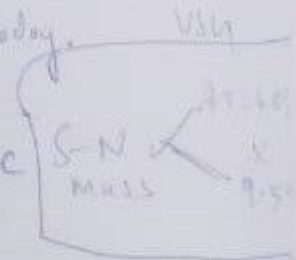

q/s/B Dr. N. Loni

⑤ Single Drug IAC (Morphine) (5000mg 7740)

⑥ TTT to Inferior lumen (Doe)

NFS

23/4/25
230000